

Spontaneous Coronary Artery Dissection and Fibromuscular Dysplasia: Vasculopathies With a Predilection for Women

Siiri E. Iismaa, PhD^{a,b}, Stephanie Hesselton, PhD^a,
Lucy McGrath-Cadell, MD^{b,c}, David W. Muller, MD^{a,b,c},
Diane Fatkin, MD^{a,b,c}, Eleni Giannoulidou, DPhil^{a,c},
Jason Kovacic, MD, PhD^d, Robert M. Graham, MD^{a,b,c,*}

^aMolecular Cardiology and Biophysics Division, Victor Chang Cardiac Research Institute, Sydney, NSW, Australia

^bSt Vincent's Clinical School, St Vincent's Hospital, Sydney, NSW, Australia

^cFaculty of Medicine, University of NSW, Sydney, NSW, Australia

^dThe Zena and Michael A. Wiener Cardiovascular Institute, Icahn School of Medicine at Mount Sinai, New York, NY, USA

Received 23 January 2020; received in revised form 12 May 2020; accepted 24 May 2020; online published-ahead-of-print xxx

The burden of cardiovascular disease in women is being increasingly appreciated. Nevertheless, both clinicians and the general public are largely unaware that cardiovascular disease is the leading cause of death worldwide in women in all countries and that outcomes after a heart attack are worse for women than men. Of note, certain types of cardiovascular disease have a predilection for women, including spontaneous coronary artery dissection (SCAD) and fibromuscular dysplasia (FMD). Although uncommon, SCAD is being increasingly recognised as the cause of an acute coronary syndrome (ACS) and can recur. It is a potentially fatal, under-diagnosed condition that affects relatively young women, who often have few traditional risk factors, and is the commonest cause of a myocardial infarction associated with pregnancy. In contrast, FMD often remains silent but when manifested can also cause major sequelae, including renal infarction, stroke, cervical artery dissection and gut infarction. Here we provide an update on the diagnosis, aetiology and management of these important disorders that overwhelmingly affect women.

Keywords

Spontaneous coronary artery dissection • Fibromuscular dysplasia • Women • Heart disease

Introduction

Cardiovascular disease (CVD, mainly coronary heart disease [CHD] and stroke) in women is under-recognised, under-appreciated and under-treated. Yet, CVD remains the leading cause of death in women worldwide, including in both developed and under-developed countries [1], outranking death due to breast cancer by seven-fold [2].

Historically, CVD has been seen as predominantly affecting men, partly because mortality rates for CHD are higher in men than women at all ages [3]. However, because

women live longer, CVD events in women may outnumber those in men such that there is little difference between the sexes when the lifetime risk of CVD is considered [4]. Moreover, recurrent myocardial infarction and death within one year of an index event occur much more commonly in women than in men [5].

Of concern, is that not only the general public but also clinicians are unaware that CHD is the leading global cause of death in women [1]. Also, women are less likely than men to receive preventative therapies, such as aspirin, statins and lifestyle changes, despite the fact that there is good evidence

*Corresponding author at: Victor Chang Cardiac Research Institute, 405 Liverpool St, Darlinghurst, Sydney, NSW 2010, Australia; Email: b.graham@victorchang.edu.au
© 2020 Australian and New Zealand Society of Cardiac and Thoracic Surgeons (ANZSCTS) and the Cardiac Society of Australia and New Zealand (CSANZ).
Published by Elsevier B.V. All rights reserved.

that they are effective secondary prevention strategies not only in men but also in women. Furthermore, when prescribed medications, women are less likely to be treated aggressively to achieve desired target goals of blood pressure reduction, lipid lowering or glucose control in diabetics [1,6]. Perhaps most alarming is that female patients of male cardiologists have worse outcomes, that is higher mortality, than male patients, with no such gender differential when the treating cardiologist is female [7].

A further consideration with respect to CVD in women is the fact that in addition to traditional risk factors for CVD (age, smoking, diabetes, high blood pressure, dyslipidaemia, family history), there are also female-specific risk factors, including early menarche, early menopause, history of miscarriages, early age at first birth, history of still births, gestational diabetes, pre-eclampsia, etc. [8]. Moreover, certain forms of CVD have a predilection for women, including SCAD, FMD, Takotsubo cardiomyopathy (TC), heart failure with preserved ejection fraction (HFpEF), peripartum cardiomyopathy and myocardial infarction with non-obstructed coronary arteries (MINOCA). In this review we will consider recent advances in our understanding of both SCAD and FMD, two disorders that commonly co-exist.

Spontaneous Coronary Artery Dissection

Definition and Epidemiology

Spontaneous coronary artery dissection is a disease that affects the epicardial coronary arteries. It presents as an ACS (ST elevation myocardial infarct [STEMI], non-STEMI or unstable angina) or sudden death. It is due to a spontaneous bleed into the wall of a coronary artery leading to an intramural haematoma (IMH) [9,10]. The IMH causes the wall of the culprit vessel to bulge into the lumen thereby obstructing blood flow to the myocardium that is perfused by the affected artery (Figure 1).

SCAD predominantly affects women (>90% of cases), who are relatively young (45–52 years), often not overweight, with a low incidence of traditional risk factors but a higher prevalence of migraine, depression and anxiety [11,12]. It accounts for 2–4% of all cases of ACS, is the commonest cause of a myocardial infarction (MI) associated with pregnancy, occurring predominantly in the first post-partum week, and has been reported to cause 0.5% of sudden death at autopsy [13]. Although ≈60% of affected women are post-menopausal, it can also affect women in their twenties [2]. It is under-diagnosed, since a myocardial infarction is often not considered as a diagnosis in younger women presenting with chest pain or other ACS symptoms, or a diagnostic angiogram or a troponin level is not obtained.

Pathology – SCAD or “SCAB”?

Although detailed pathological studies of SCAD-affected vessels are limited, recent studies confirm older reports

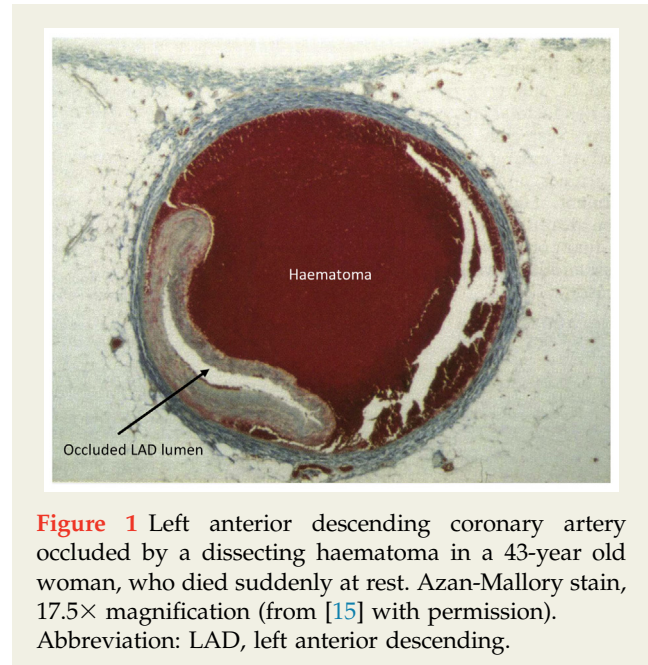

Figure 1 Left anterior descending coronary artery occluded by a dissecting haematoma in a 43-year old woman, who died suddenly at rest. Azan-Mallory stain, 17.5× magnification (from [15] with permission). Abbreviation: LAD, left anterior descending.

that the IMH forms either between the inner two-thirds and the outer third of the tunica media or between the media and adventitia [14–16]. The IMH is thought to form as a result of an intimal tear due to spontaneous disruption of the endothelium, which allows blood to track from the lumen into the vessel wall where it forms a false lumen. In this situation, the true and false lumens are contiguous. Angiographically, this lesion, classified as Type 1 (30% of cases; Figure 2) [12], is characterised by the appearance of an intimal flap, and given the contiguity of the true and false lumens, contrast material tracks freely into the false lumen causing vessel wall staining. Alternatively, an IMH is thought to result from disruption of vasa vasorum within the vessel wall, with no direct connectivity between the IMH and the true lumen, which precludes entry of contrast material into the vessel wall. Angiographically, these lesions, classified as Type 2 or 3 (≈67 and 3% of cases, respectively; Figure 2), are evident as coronary artery narrowing but without a flap or vessel wall staining. It remains unclear if the latter mechanism might be the initiating pathology, which then leads to intimal disruption as the IMH expands leading to intimal fissuring and a tear as the IMH progresses and increases pressure in the false lumen [17]. Optical coherence tomography (OCT) studies suggest that SCAD patients have a higher density of coronary adventitial vasa vasorum in the non-culprit segments adjacent to the coronary artery regions affected by the SCAD [18]. Rupture of these proliferative vasa vasorum could result in micro-haematomas between the media and adventitia leading to coronary artery dissection. However, it is unclear if this proliferation of vasa vasorum is causal or merely a reactive response to dissection in the adjacent culprit vessel segment.

Like atherosclerotic coronary artery disease (asCAD), myocardial infarction in SCAD patients is also due to

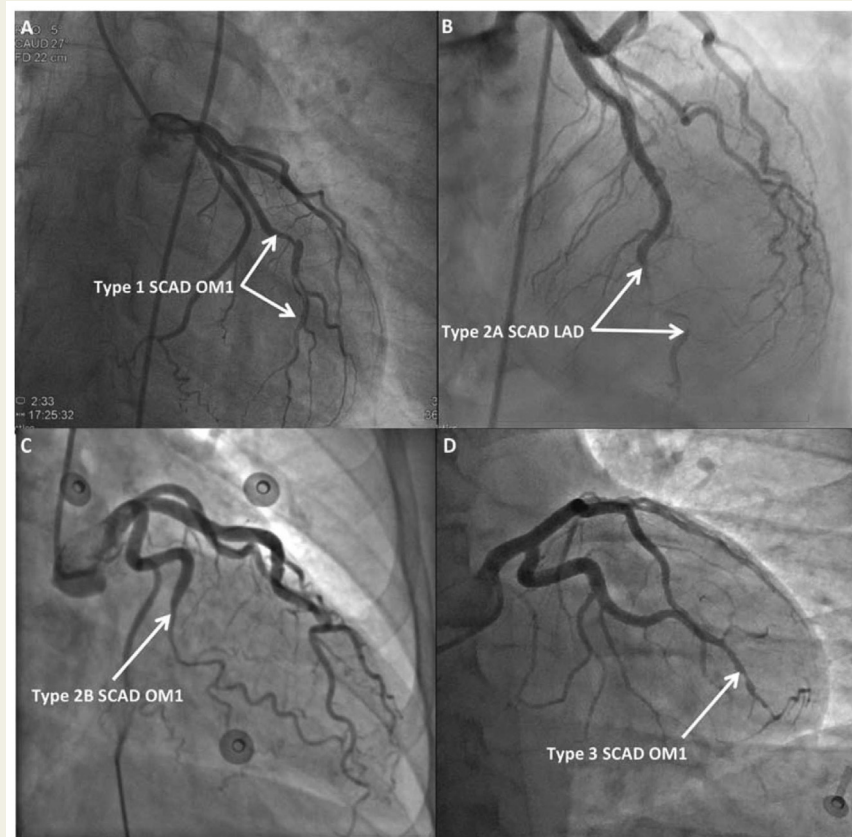

Figure 2 Coronary angiograms showing different types of SCAD. (A) Arrows show a dissection flap in the obtuse marginal branch of the circumflex coronary artery consistent with type 1 SCAD. (B) Arrows show diffuse stenosis of the left anterior descending coronary artery consistent with type 2A SCAD. (C) Arrow shows diffuse stenosis to the apical tip of the obtuse marginal branch of the circumflex coronary artery consistent with type 2B SCAD. (D) Arrow shows focal tubular stenosis of the obtuse marginal branch of the circumflex coronary artery consistent with type 3 SCAD. This figure was published in *Heart, Lung and Circulation*, Vol 27, Graham RM, McGrath-Cadell L, Muller DWM, Holloway CJ, The Mystery and Enigma of Spontaneous Coronary Artery Dissection, pp 401-405, Copyright Elsevier (2018) [10]. Abbreviations: LAD, left anterior descending; SCAD, spontaneous coronary artery dissection.

obstruction of coronary blood flow, albeit primarily due to an IMH causing the vessel wall to bulge into the affected coronary artery lumen, rather than to plaque and thrombi. Given this obstruction to coronary blood flow, we would argue that SCAD is *not* a cause of MINOCA, despite suggestions to the contrary [19].

In contrast to asCAD, however, SCAD is primarily a *bleeding* disorder and not a thrombotic disorder. Although occlusion of the true lumen may be worsened by thrombi, OCT studies indicate that, compared to the IMH, thrombi play only a small role in impairing myocardial perfusion [20–23]. To remind ourselves of the primary haemorrhagic nature of the lesion, which then progresses to secondarily cause vessel wall dissection, SCAD should perhaps more correctly be described as a “**spontaneous coronary artery bleed**” or **SCAB**. Nor is this merely a semantic issue—it has therapeutic implications as, at present, the management of SCAD largely mimics that of asCAD, with therapy (*vide infra*) being directed at a thrombotic, rather than a primary bleeding disorder, which may be detrimental [24,25].

Aetiology

The aetiology of SCAD is likely to be multifactorial, with a high proportion of cases being associated with predisposing vasculopathies, particularly FMD (found in 45–86% of cases) and migraine [11], and possibly even TC [26,27].

Familial clustering of SCAD has been reported [28], suggesting a potential genetic aetiology. In a recent study, we found that 23 of 235 SCAD cases (8.8%) showed familial clustering involving sister-sister pairs in six families, three first-degree cousins in one family (Figure 3), two first-degree cousins in two families, a mother-son pair, and a family with concordant monozygotic twins i.e. both twins having had SCAD [29].

Very little is known, however, about the genetic defects that predispose to SCAD. In a multi-centre study involving 1,055 SCAD cases and 7,190 controls, we recently identified a common variant (rs9349379-A) in the PHACTR1/EDN1 genetic locus as the first risk allele for SCAD. This variant has been previously been associated with FMD [30]. The

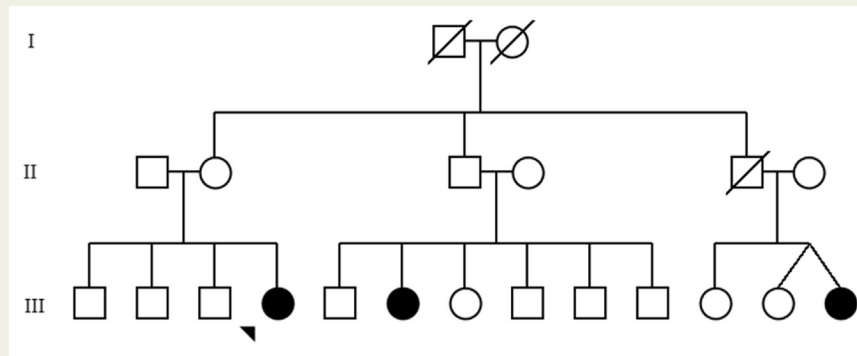

Figure 3 Pedigree of a family in which three first cousins (generation III) had a spontaneous coronary artery dissection (SCAD) episode at age 40 (propositus; indicated by the arrowhead), 51 and 37 years.

association of rs9349379-A with SCAD was highly significant (OR 1.65; $p=6.76 \times 10^{-21}$) and independent of FMD. Interestingly, the minor allele at this locus, rs9349379-G, has been associated with aSCAD [31].

In addition to these findings, rare variants in several genes have been identified in a small number of SCAD cases (<5% to 8%) [11,32]. Although it remains to be determined whether these variants are truly disease-causing, the association of the genes involved with other disorders points to possible biological pathways that might be involved in SCAD pathogenesis. These include polycystic kidney disease (*PKD1*, encoding polycystin 1), α_1 -antitrypsin deficiency and inherited connective tissue disorders, such as vascular Ehlers Danlos syndrome (*COL3A1* mutations encoding type 3 collagen), Marfan's syndrome (*FBN1* mutations encoding fibrillin 1), Loeys-Dietz syndrome (*TGFBR-1* and 2 mutations encoding transforming growth factor beta receptor-1/2 mutations, and *SMAD3* mutations), and nail-patella syndrome (*LMX1B* mutations encoding LIM Homeobox Transcription Factor 1 β). Other genes that have been suggested to be associated with SCAD include *F11R* (encoding the F11 receptor, a component of the intercellular tight junction [33]) and *TLN1* (encoding talin 1, a large protein of the integrin adhesion complex [34]).

Most studies reported to date involve predominantly Caucasian patients. Whether genetic associations and other features of SCAD differ in other ethnic groups is unclear, but it is of interest that a recent analysis of SCAD in patients of predominantly (>80%) Arabic ethnicity found a much higher incidence of SCAD (49%) in men, who were relatively young (44 years). This may indicate differing genetic influences or may reflect the high incidence of consanguinity in Arabic families. In addition, variants in *TSR1*, encoding a protein involved in ribosomal 40S assembly, have been associated with the development of SCAD in the Chinese Han population. However, this was an unusual population as only 18% of 85 patients studied were women and cases with atherosclerotic coronary artery disease were not excluded [35].

In addition to a genetic predisposition, environmental factors appear to be important risk factors and triggers of SCAD events, as suggested by our identification of a family

in which monozygotic twins are discordant for SCAD [29]. Hormonal influences in the context of pregnancy or menopause may also be potential risk factors and SCAD can also occur in association with systemic inflammatory disorders (such as systemic lupus erythematosus, Crohn's disease and ulcerative colitis etc.). Other environmental factors include stressors that likely increase cardiocirculatory shear stress, such as extreme physical effort (particularly isometric exercise), intense Valsalva-like activities (e.g. coughing, retching, childbirth) and severe emotional stress.

Taken together, it seems reasonable to postulate that SCAD pathogenesis involves a genetic predisposition, that is likely multi-genic, coupled with an environmental insult (e.g. increased thoracolumbar pressure or a catecholamine surge) that together precipitate an endothelial tear or vasa vasorum rupture. However, more clinical and experimental studies are needed to understand the complex pathogenesis of this disorder. Since coronary artery samples are not available from SCAD survivors, an alternative approach to understanding disease pathogenesis, which we are currently exploring [36], is to evaluate phenotypic differences between patients versus controls in blood vessel cells differentiated from induced pluripotent stems cells (iPSCs).

Clinical Presentation

In most cases the clinical presentation of SCAD is analogous to that of other causes of ACS (i.e. chest pain, radiation to the arm, nausea or vomiting, diaphoresis, dyspnoea etc.) and associated with elevated cardiac enzymes. Electrocardiograph (ECG) changes may be absent or show either a STEMI or NSTEMI, in approximately a 1:1 ratio. Complications include ventricular arrhythmias in up to 11% of cases, cardiogenic shock (<5% of cases) or sudden death (<1% of cases) [11,12]. Troponin elevations are generally less than those observed with MIs due to aSCAD, and left ventricular ejection fraction (LVEF) is relatively preserved. Patients with pregnancy-associated SCAD (PA-SCAD) have a higher incidence of complications, less well-preserved contractile function, and are more likely to have a history of infertility therapy, multiple childbirth and pre-eclampsia [37].

Diagnosis and Management

After identification of the clinical syndrome by ECG and a troponin blood test, diagnosis is by coronary angiography with or without intracoronary nitroglycerin administration. In addition, OCT and intravascular ultrasonography (IVUS) may be useful, particularly in diagnosing Type 3 SCAD lesions, which can be difficult to distinguish from aSCAD. However, they involve large bore catheters and guidewire insertion, while OCT also involves an intra-coronary contrast injection at relatively high flow rate. All of these factors can cause extension of the dissection. In general, a hallmark of SCAD is that the unaffected coronaries are normal with little or no plaque, save for increased tortuosity that is four times more likely to be present than in matched controls [38]. Computed tomography (CT) coronary angiography may be useful for evaluating vessel healing after a SCAD event, however, because of its lower resolution, is not recommended for initial diagnosis.

SCAD can affect any coronary artery, with the left anterior descending artery and its branches being most commonly involved (45–61% of cases), followed by the circumflex (15–45%), right coronary artery (10–39%) and left main (4%). Most often the distal regions of these vessels are involved, but dissections can be long and affect almost the entire length of a vessel. Multiple vessels can be affected simultaneously in 9–23% of cases [39–41], including even the simultaneous involvement of all three major coronary vessels, which resulted in sudden death [16].

Given the high prevalence of extra-coronary FMD in SCAD patients, routine screening for FMD by non-invasive head-to-pelvis CT angiography or magnetic resonance angiography is recommended [42].

Management of SCAD is generally conservative and supportive, since outcomes from percutaneous coronary interventions (PCIs) are much less favourable than for aSCAD lesions [11]. Anticoagulation therapy, particularly with heparin and thrombolytics should be avoided to prevent further bleeding into the IMH, unless angiography and/or OCT or IVUS show an intraluminal thrombus. In contrast to the treatment of atherosclerotic coronary artery disease post-PCI, there is currently no consensus view on the use of dual antiplatelet therapy (DAPT) in patients with SCAD. We would argue, however, that given the inherent haemorrhagic, rather than thrombotic, nature of SCAD, DAPT should be reserved for those undergoing PCI, but otherwise should be avoided, particularly in those with a Type 2/3 lesion, where thrombus formation is not an issue. Similarly, there is no rationale for long-term aspirin therapy or for statins in the absence of coronary artery plaque or dyslipidaemia, unless there is evidence of endothelial dysfunction [43]. Coronary artery bypass grafting is reserved for those with persistent pain or major complications. In patients with migraine, vasoconstrictor therapies, such as triptans, should be avoided. Cardiac rehabilitation is recommended for all patients, although consideration must be given to younger female patients, who

may feel uncomfortable undertaking such programs in front of a majority of older men.

Outcomes

Spontaneous healing of the dissected vessel is the norm and generally is complete within 35 days. In-hospital mortality is low (<5%), although major adverse cardiovascular events, particularly recurrent chest pain, occur in up to >50% of cases [37,44]. A retrospective registry suggests that progression of SCAD with clinical worsening plus evidence of new coronary artery obstruction occurs in \approx 18% of cases. If progression occurs, in most cases (91%) it is observed within the first 6 days of the index event [45]. This is important for patient management as it suggests a timeframe for in-hospital cardiac monitoring. Factors associated with progression include Type 2/3 lesions, that is, an IMH without an intimal tear, multi-vessel involvement, presentation with a STEMI, more severe luminal artery stenosis or longer length of intimal tear, lower LVEF, or with FMD on screening. Recurrences occur in up to 30% of cases and almost always involve a different branch of the coronary tree than the index event. Up to five recurrences have been reported in a single patient, all involving different coronary artery branches, with healing between episodes [46]. Only blood pressure control using standard therapies, such as angiotensin converting enzyme inhibitors, angiotensin receptor blockers, etc., and β -blocker therapy (and perhaps calcium channel blockers) have been shown in observational studies to reduce recurrences [47].

High Burden of Linked Morbidities

Recurrent chest pain can be a diagnostic and management challenge requiring repeated cardiac enzyme measurements as well as ECG and coronary angiographic evaluations. In peri-menopausal women it can be catamenial, i.e. occurring 1–2 days before the next menstrual cycle, due possibly to the fall in oestrogens at that time, which are vasodilatory. In addition, anxiety and depression as well as insomnia and even frank post-traumatic stress disorder [48], occur commonly. Contributing factors include the unexpected nature of SCAD, relatively high recurrence rates, lack of known treatments, uncertainty regarding when to return to exercise and how much can be performed safely, and lack of guidelines as to how much weight can be safely lifted after a SCAD event (an issue of particular significance for women who have had an episode of PA-SCAD and now have a young child to care for).

Rehabilitation programs tailored for SCAD patients, in which weight lifting is limited to <9 kg in women and <22 kg in men, and isometric exercise and extensive Valsalva manoeuvres are avoided, and heart rate is kept low, have been reported to be well-tolerated and beneficial [44,49]. Moreover, there is no data to indicate that moderate exercise should be restricted and, unless the SCAD event occurred during intense exercise, it may be particularly beneficial if it reduces emotional stress.

Fibromuscular Dysplasia

Definition and Epidemiology

Like SCAD, FMD (fibromuscular hyperplasia or fibromuscular fibroplasia) is a non-atherosclerotic, non-inflammatory vasculopathy with dysplastic growth of medium-sized arteries, that predominantly affects women (>90% of cases) with a mean age at diagnosis of 52 years, although it can affect children as young as 5 years. It most likely has a genetic component to its aetiology, although familial clustering is low ($\approx 10\%$). It manifests as arterial stenoses, tortuosity, aneurysms, or dissection causing high blood pressure or infarction (renal artery involvement), or migraine, transient ischaemic attacks or stroke (cervical artery involvement).

The prevalence of FMD in the general population is not known, as many patients are asymptomatic. However, in a retrospective review of renal angiograms performed in >2,500 potential kidney donors, the prevalence of FMD was found to be between 3.8 and 6.6% [50].

Pathology

Although it can affect almost any vascular bed, the renal (80% of cases) and extracranial carotid arteries (74%) are the most commonly affected, with mesenteric and iliac arteries being less commonly involved. Coronary artery FMD or involvement of veins has been reported but are both extremely rare [51,52].

There are various types of FMD. An older and now seldom used histopathological classification system was based on the dominant arterial wall layer involved, namely, intimal, medial, or adventitial (peri-medial). These accounted for 5, 85 and 10% of cases of renal artery FMD, respectively [53]. However, due to a change in management from surgery to catheter-based therapy (e.g. angioplasty), FMD vascular

samples are now rarely obtained and FMD is now classified angiographically as focal or multi-focal. Multi-focal FMD is the most common form and appears angiographically as alternating stenoses caused by fibromuscular ridges due to excessive myofibroblast proliferation, and dilation caused by smooth muscle cell/fibroblast/matrix destruction and loss, giving a “string of beads” appearance (Figure 4). Focal FMD is less common and characterised by a discrete focal stenosis due to intimal fibroplasia or, uncommonly, to medial hyperplasia or adventitial fibroplasia, with collagen replacement of the fibrous adventitia. The presence of at least one focal or multi-focal arterial lesion is required to establish the diagnosis of FMD, whereas an aneurysm, dissection or vessel tortuosity, alone, is not. However, if a patient has a focal or multi-focal lesion in one vascular bed, the presence of an aneurysm, dissection or tortuosity in another is considered to be due to multi-vessel FMD involvement of all affected vascular beds [42].

Aetiology

Like SCAD, the cause of FMD is largely unknown but it appears almost certain to arise due to a combination of genetic and environmental factors. In addition, there is evidence that smoking, hormonal effects, mechanical stress and the paucity of vasa vasorum in the renal, extracranial carotid and external iliac arteries may play a role. Hormonal effects are suggested by the female predilection of FMD and by the known profound alterations in vascular wall smooth muscle and elastic tissue associated with pregnancy [54–58].

Renal artery traction due to ptotic kidneys (the right kidney, sitting below the liver with its longer artery, is more susceptible to FMD than the left; and, almost 80% of unilateral renal artery lesions occur on the right), internal carotid stretching over the upper cervical vertebrae, and tension in

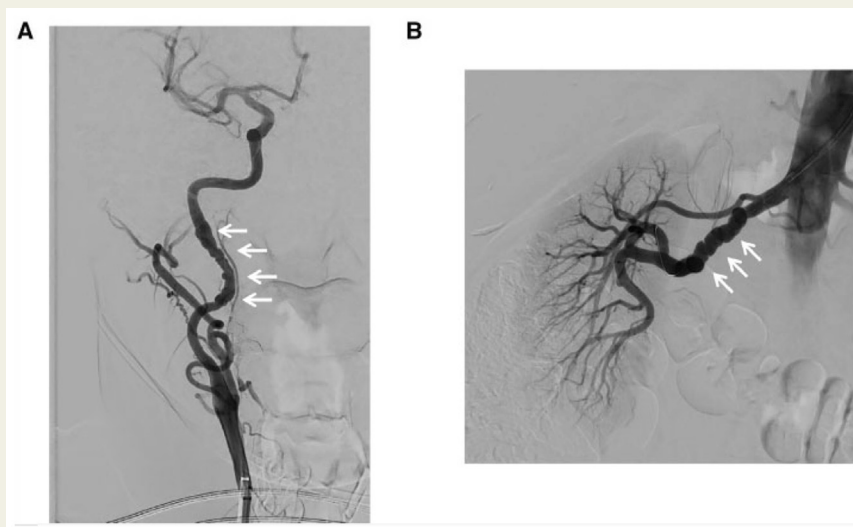

Figure 4 Typical angiographic appearance of multi-focal fibromuscular dysplasia (FMD) (indicated by white arrows) affecting (A) carotid and (B) renal arteries (from [61] with permission).

the superior mesenteric artery from the weight of the viscera, may be important mechanical factors contributing to FMD aetiology. In addition, excessive pulsatility of the tortuous arteries frequently observed in FMD vessels may contribute to FMD pathology by causing mural microtrauma.

Renal, extracranial carotids, and external iliac arteries have few vasa vasorum, which may predispose the vessel to mural ischaemia and, thus, the development of dysplastic lesions and, experimentally, an FMD-like lesion is observed with occlusion of the vasa vasorum [59].

As indicated, a genetic predisposition to FMD pathogenesis is very likely, although gene variants suggested to be involved, including those for angiotensin-converting enzyme, α 1-antitrypsin, α -smooth muscle actin, collagen 3A, and transforming growth factors- β 1 and - β 2 genes, have not been replicated [50]. In addition, whole exome sequencing of 16 cases of FMD failed to find any robust genetic variants [60]. At present, only a single FMD-associated genetic locus has been identified, this being the rs9349379-A risk allele in the PHACTR1/EDN1 genetic locus [30], as also described above for SCAD. However, Olin and colleagues [61] recently reported the identification of a unique proteogenomic signature in the plasma of women with multi-focal FMD. Combining these data with machine learning approaches allowed the development of a provisional blood-based diagnostic test for the disease.

Presentation

Clinically, FMD presentation varies depending on the arterial bed involved. Although many lesions are silent, hypertension is observed most often with renal artery involvement, while headaches, pulsatile tinnitus, dizziness or migraine and, less commonly, amaurosis fugax, Horner's syndrome or cranial nerve palsies, are observed with cervical artery FMD, and weight loss or mesenteric angina is observed with mesenteric artery stenosis. More severe phenotypes result from end-organ ischaemia, such as renal dissection and infarction, transient ischaemic attacks, subarachnoid haemorrhage, cervical artery dissection or stroke, myocardial infarction or gut infarction.

Diagnosis and Management

Given the lack of specific symptoms in many cases, early diagnosis is challenging and, not infrequently, FMD is found incidentally when angiography or Doppler studies are performed for some other indication e.g. evaluation of potential renal donor kidneys, or to evaluate a carotid or renal bruit, respectively. Hence, the need for a diagnostic test as is being developed by Olin et al. [61]. Both non-invasive tests (duplex ultrasonography, magnetic resonance angiography, CT angiography) and invasive tests (catheter angiography) are used to diagnose FMD. Catheter-based angiography, although invasive, remains the gold standard for identifying FMD stenoses, aneurysms and arterial dissections. However, in common use, CT angiography is perhaps the preferred

methodology as it offers the greatest resolution and accuracy of the non-invasive modalities.

Unlike the recommendations for SCAD, in the absence of contraindications, antiplatelet therapy (i.e. aspirin 75–100 mg daily) is considered reasonable for patients with FMD to prevent thrombotic and thromboembolic complications [42]. For patients suffering from refractory hypertension resulting from renal FMD causing significant renal artery stenosis, catheter-based balloon angioplasty is an accepted and well-proven therapy. While much less common, intra-cerebral aneurysms are often also treated by catheter-based coil embolisation. Otherwise, there are currently no disease-specific treatments or drug therapies targeting the dysplastic vascular lesions of FMD. Other management varies depending on organ involvement and presentation, as considered in detail elsewhere [42,50,62].

Outcomes

Outcomes are variable, depending on organ involvement and sequelae (e.g. aneurysm rupture, dissection and infarction, etc.). Multi-focal lesions generally show little, if any, progression and in the absence of hypertension there is no good evidence that such lesions in renal arteries should be treated. Although predominantly a disease of women, men appear to have a more aggressive course, with aneurysms and dissections occurring twice as often as in women [63]. Like SCAD, lack of specific treatments and uncertainty of outcomes lead to considerable anxiety in many patients that needs to be considered when treating patients with FMD, since very “dark” metaphorical analogies like “[Living with] A sword of Damocles” have been used to describe what it means to live with the disorder [64].

Conclusions

Spontaneous coronary artery dissection and FMD are important vasculopathies that both predominantly affect women. With the former, there is exclusive involvement of the muscular epicardial coronary arteries, whereas the latter can affect virtually any vascular bed but has a predilection for renal, extracranial carotid, mesenteric and iliac arteries. The mean age of presentation is similar for both disorders, although FMD can also occur in children. Both show familial clustering, although with a low prevalence, and both are associated with significant long-term morbidities due to the lack of specific therapies and the potential for recurrences or major sequelae. In addition, the identification of both disorders has increased dramatically, particularly for SCAD, with the development and application of high-resolution angiographic techniques.

Of interest, despite differences in the arterial beds involved, the findings that extra-coronary FMD is detected commonly in SCAD patients and that both have a genetic predisposition to their aetiology (the same genetic locus being associated with both disorders) suggest that they share at least some of the same molecular mechanisms underlying their pathophysiology.

Nevertheless, important differences between SCAD and FMD include the abrupt presentation of SCAD with a significant prevalence of associated major adverse cardiovascular events, including myocardial infarction and sudden death, whereas many cases of FMD are silent, with the disorder only being diagnosed incidentally when an unrelated diagnostic procedure is performed.

Progress in our understanding of their pathophysiology is hampered by the paucity of tissue available for histological evaluation and by the relatively small number of patients involved and, thus, available for clinical trials of various treatments and interventions. To obviate this issue requires multi-centre collaborative studies that allow pooling of cohorts and the use of social media platforms for patient identification—both of which have already been applied successfully, although much work remains if we are to significantly improve outcomes from these major vasculopathies.

Funding Sources

Studies from the authors' laboratory were supported in part by grants from the Cardiac Society of Australia and New Zealand, Australia; National Health and Medical Research Council, Australia (Grant number APP1161200); St Vincent's Clinic Foundation, Australia; Catholic Archdiocese of Sydney, Australia; Perpetual Philanthropy, Australia; NSW Health CVD Clinician-Scientist Grant, Australia; SCAD Research Inc., Australia and National Institutes of Health, USA (Grant numbers R01HL130423, R01HL135093).

Competing Interest Statement

We report no competing interest associated with the work reported in this manuscript.

Conflicts of Interest

There are no conflicts of interest to disclose.

Acknowledgements

We thank all SCAD patients involved in our studies, particularly Sarah Ford, Pamela McKenzie and Liz Stern, and all colleagues who have referred patients.

References

- [1] Woodward M. Cardiovascular disease and the female disadvantage. *Int J Environ Res Public Health* 2019;16:e1165.
- [2] Public Health Agency of Canada. Tracking heart disease and stroke in Canada. Ottawa, Canada: Public Health Agency of Canada, Canadian Government; 2009.
- [3] Bots SH, Peters SAE, Woodward M. Sex differences in coronary heart disease and stroke mortality: a global assessment of the effect of ageing between 1980 and 2010. *BMJ Glob Health* 2017;2:e000298.
- [4] Leening MJ, Ferket BS, Steyerberg EW, Kavousi M, Deckers JW, Nieboer D, et al. Sex differences in lifetime risk and first manifestation of cardiovascular disease: prospective population based cohort study. *BMJ* 2014;349:g5992.
- [5] Australian Institute of Health and Welfare. Australia's health 2018. Canberra, Australia: Australian Institute of Health and Welfare, Australian Government; 2018.
- [6] Garcia M, Mulvagh SL, Merz CN, Buring JE, Manson JE. Cardiovascular disease in women: clinical perspectives. *Circ Res* 2016;118:1273–93.
- [7] Greenwood BN, Carnahan S, Huang L. Patient-physician gender concordance and increased mortality among female heart attack patients. *Proc Natl Acad Sci U S A* 2018;115:8569–74.
- [8] Peters SA, Woodward M. Women's reproductive factors and incident cardiovascular disease in the UK Biobank. *Heart* 2018;104:1069–75.
- [9] McGrath-Cadell L, McKenzie P, Emmanuel S, Muller DW, Graham RM, Holloway CJ. Outcomes of patients with spontaneous coronary artery dissection. *Open Heart* 2016;3:e000491.
- [10] Graham RM, McGrath-Cadell L, Muller DWM, Holloway CJ. The mystery and enigma of spontaneous coronary artery dissection. *Heart Lung Circ* 2018;27:401–5.
- [11] Hayes SN, Kim ESH, Saw J, Adlam D, Arslanian-Engoren C, Economy KE, et al. Spontaneous coronary artery dissection: current state of the science: a scientific statement from the American Heart Association. *Circulation* 2018;137:e523–57.
- [12] Gilhofer TS, Saw J. Spontaneous coronary artery dissection: a review of complications and management strategies. *Expert Rev Cardiovasc Ther* 2019;17:275–91.
- [13] Hill SF, Sheppard MN. Non-atherosclerotic coronary artery disease associated with sudden cardiac death. *Heart* 2010;96:1119–25.
- [14] Robinowitz M, Virmani R, McAllister HAJ. Spontaneous coronary artery dissection and eosinophilic inflammation: a cause and effect relationship? *Am J Med* 1982;72:923–8.
- [15] Basso C, Morgagni GL, Thiene G. Spontaneous coronary artery dissection: a neglected cause of acute myocardial ischaemia and sudden death. *Heart* 1996;75:451–4.
- [16] Lepper PM, Koenig W, Moller P, Perner S. A case of sudden cardiac death due to isolated eosinophilic coronary arteritis. *Chest* 2005;128:1047–50.
- [17] Jackson R, Al-Hussaini A, Joseph S, van Soest G, Wood A, Macaya F, et al. Spontaneous coronary artery dissection: pathophysiological insights from optical coherence tomography. *JACC Cardiovasc Imaging* 2019;12:2475–88.
- [18] Kwon TG, Gulati R, Matsuzawa Y, Aoki T, Guddeti RR, Herrmann J, et al. Proliferation of coronary adventitial vasa vasorum in patients with spontaneous coronary artery dissection. *JACC Cardiovasc Imaging* 2016;9:891–2.
- [19] Tamis-Holland JE, Jneid H, Reynolds HR, Agewall S, Brilakis ES, Brown TM, et al. Contemporary diagnosis and management of patients with myocardial infarction in the absence of obstructive coronary artery disease: a scientific statement from the American Heart Association. *Circulation* 2019;139:e891–908.
- [20] Tweet MS, Eleid MF, Best PJ, Lennon RJ, Lerman A, Rihal CS, et al. Spontaneous coronary artery dissection: revascularization versus conservative therapy. *Circ Cardiovasc Interv* 2014;7:777–86.
- [21] Saw J, Aymong E, Sedlak T, Buller CE, Starovoytov A, Ricci D, et al. Spontaneous coronary artery dissection: association with predisposing arteriopathies and precipitating stressors and cardiovascular outcomes. *Circ Cardiovasc Interv* 2014;7:645–55.
- [22] Alfonso F, Paulo M, Dutary J. Endovascular imaging of angiographically invisible spontaneous coronary artery dissection. *JACC Cardiovasc Interv* 2012;5:452–3.
- [23] Saw J, Mancini GB, Humphries K, Fung A, Boone R, Starovoytov A, et al. Angiographic appearance of spontaneous coronary artery dissection with intramural hematoma proven on intracoronary imaging. *Catheter Cardiovasc Interv* 2016;87:E54–61.
- [24] Shamloo BK, Chintala RS, Nasur A, Ghazvini M, Shariat P, Diggs JA, et al. Spontaneous coronary artery dissection: aggressive vs. conservative therapy. *J Invasive Cardiol* 2010;22:222–8.
- [25] Zupan I, Noc M, Trinkaus D, Popovic M. Double vessel extension of spontaneous left main coronary artery dissection in young women treated with thrombolytics. *Catheter Cardiovasc Interv* 2001;52:226–30.
- [26] Kato K, Lyon AR, Ghadri JR, Templin C. Takotsubo syndrome: aetiology, presentation and treatment. *Heart* 2017;103:1461–9.
- [27] Bucchieri D, Zambelli G. The link between spontaneous coronary artery dissection and takotsubo cardiomyopathy: analysis of the published cases. *J Thorac Dis* 2017;9:5489–92.
- [28] Goel K, Tweet M, Olson TM, Maleszewski JJ, Gulati R, Hayes SN. Familial spontaneous coronary artery dissection: evidence for genetic susceptibility. *JAMA Intern Med* 2015;175:821–6.
- [29] McGrath-Cadell L, Hesselton S, Iismaa SE, Mishra K, Wong CMY, Fatkin D, et al. Familial clustering of spontaneous coronary artery dissection. *Eur Heart J* 2019;40:P5540.

- [30] Kiando SR, Tucker NR, Castro-Vega LJ, Katz A, D'Escamard V, Treard C, et al. PHACTR1 Is a genetic susceptibility locus for fibromuscular dysplasia supporting its complex genetic pattern of inheritance. *PLoS Genet* 2016;12:e1006367.
- [31] Adlam D, Olson TM, Combaret N, Kovacic JC, Iismaa SE, Al-Hussaini A, et al. Association of the PHACTR1/EDN1 genetic locus with spontaneous coronary artery dissection. *J Am Coll Cardiol* 2019;73:58–66.
- [32] Kaadan MI, MacDonald C, Ponzini F, Duran J, Newell K, Pitler L, et al. Prospective cardiovascular genetics evaluation in spontaneous coronary artery dissection. *Circ Genom Precis Med* 2018;11:e001933.
- [33] Fahey JK, Williams SM, Tyagi S, Powell DR, Hallab JC, Chahal G, et al. The intercellular tight junction and spontaneous coronary artery dissection. *J Am Coll Cardiol* 2018;72:1752–3.
- [34] Turley TN, Theis JL, Sundsbak RS, Evans JM, O'Byrne MM, Gulati R, et al. Rare missense variants in TLN1 are associated with familial and sporadic spontaneous coronary artery dissection. *Circ Genom Precis Med* 2019;12:e002437.
- [35] Sun Y, Chen Y, Li Y, Li Z, Li C, Yu T, et al. Association of TSR1 variants and spontaneous coronary artery dissection. *J Am Coll Cardiol* 2019;74:167–76.
- [36] Mishra K, Junday K, Wong CMY, Chan AY, Hesselson S, Muller DW, et al. Generation of VCCRI001-A, a human induced pluripotent stem cell line, from a patient with spontaneous coronary artery dissection. *Stem Cell Res* 2019;41:101584.
- [37] Tweet MS, Hayes SN, Cods E, Gulati R, Rose CH, Best PJM. Spontaneous coronary artery dissection associated with pregnancy. *J Am Coll Cardiol* 2017;70:426–35.
- [38] Eleid MF, Guddeti RR, Tweet MS, Lerman A, Singh M, Best PJ, et al. Coronary artery tortuosity in spontaneous coronary artery dissection: angiographic characteristics and clinical implications. *Circ Cardiovasc Interv* 2014;7:656–62.
- [39] Tweet MS, Hayes SN, Pitta SR, Simari RD, Lerman A, Lennon RJ, et al. Clinical features, management, and prognosis of spontaneous coronary artery dissection. *Circulation* 2012;126:579–88.
- [40] Rogowski S, Maeder MT, Weilenmann D, Haager PK, Ammann P, Rohner F, et al. Spontaneous coronary artery dissection: angiographic follow-up and long-term clinical outcome in a predominantly medically treated population. *Catheter Cardiovasc Interv* 2017;89:59–68.
- [41] Lettieri C, Zavalloni D, Rossini R, Morici N, Ettori F, Leonzi O, et al. Management and long-term prognosis of spontaneous coronary artery dissection. *Am J Cardiol* 2015;116:66–73.
- [42] Gornik HL, Persu A, Adlam D, Aparicio LS, Azizi M, Boulanger M, et al. First International Consensus on the diagnosis and management of fibromuscular dysplasia. *Vasc Med* 2019;24:164–89.
- [43] Tweet MS, Best P, Hayes SN. Unique presentations and etiologies of myocardial infarction in women. *Curr Treat Options Cardiovasc Med* 2017;19:66.
- [44] Chou AY, Prakash R, Rajala J, Birnie T, Isserow S, Taylor CM, et al. The first dedicated cardiac rehabilitation program for patients with spontaneous coronary artery dissection: description and initial results. *Can J Cardiol* 2016;32:554–60.
- [45] Waterbury TM, Tweet MS, Hayes SN, Eleid MF, Bell MR, Lerman A, et al. Early natural history of spontaneous coronary artery dissection. *Circ Cardiovasc Interv* 2018;11:e006772.
- [46] Yeung DF, Saw J. Multiple recurrences of spontaneous coronary artery dissection in a woman with fibromuscular dysplasia. *Catheter Cardiovasc Interv* 2019;94:702–5.
- [47] Saw J, Humphries K, Aymong E, Sedlak T, Prakash R, Starovoytov A, et al. Spontaneous coronary artery dissection: clinical outcomes and risk of recurrence. *J Am Coll Cardiol* 2017;70:1148–58.
- [48] Edwards KS, Vaca KC, Naderi S, Tremmel JA. Patient-reported psychological distress after spontaneous coronary artery dissection: evidence for post-traumatic stress. *J Cardiopulm Rehabil Prev* 2019;39:E20–3.
- [49] Silber TC, Tweet MS, Bowman MJ, Hayes SN, Squires RW. Cardiac rehabilitation after spontaneous coronary artery dissection. *J Cardiopulm Rehabil Prev* 2015;35:328–33.
- [50] Olin JW, Gornik HL, Bacharach JM, Biller J, Fine LJ, Gray BH, et al. Fibromuscular dysplasia: state of the science and critical unanswered questions: a scientific statement from the American Heart Association. *Circulation* 2014;129:1048–78.
- [51] Moulson N, Kelly J, Iqbal MB, Saw J. Histopathology of coronary fibromuscular dysplasia causing spontaneous coronary artery dissection. *JACC Cardiovasc Interv* 2018;11:909–10.
- [52] Rosenberger A, Adler O, Lichtig H. Angiographic appearance of the renal vein in a case of fibromuscular dysplasia of the artery. *Radiology* 1976;118:579–80.
- [53] Harrison Jr EG, McCormack LJ. Pathologic classification of renal arterial disease in renovascular hypertension. *Mayo Clin Proc* 1971;46:161–7.
- [54] Stanley JC, Gewertz BL, Bove EL, Sottiturai V, Fry WJ. Arterial fibrodysplasia. Histopathologic character and current etiologic concepts. *Arch Surg* 1975;110:561–6.
- [55] Albert EN, Bhussary BR. The effects of multiple pregnancies and age on the elastic tissue of uterine arteries in the Guinea pig. *Am J Anat* 1967;121:259–69.
- [56] Danforth DN, Buckingham JC. Connective tissue mechanisms and their relation to pregnancy. *Obstet Gynecol Surv* 1964;19:715–32.
- [57] Manalo-Estrella P, Barker AE. Histopathologic findings in human aortic media associated with pregnancy. *Arch Pathol* 1967;83:336–41.
- [58] Wexler BC. Vascular degenerative changes in the uterine arteries and veins of multiparous rats. *Am J Obstet Gynecol* 1970;107:6–16.
- [59] Sottiturai V, Fry WJ, Stanley JC. Ultrastructural characteristics of experimental arterial medial fibroplasia induced by vasa vasorum occlusion. *J Surg Res* 1978;24:167–77.
- [60] Kiando SR, Barlassina C, Cusi D, Galan P, Lathrop M, Plouin PF, et al. Exome sequencing in seven families and gene-based association studies indicate genetic heterogeneity and suggest possible candidates for fibromuscular dysplasia. *J Hypertens* 2015;33:1802–10. discussion 1810.
- [61] Olin JW, Di Narzo AF, d'Escamard V, Kadian-Dodov D, Cheng H, Georges A, et al. A plasma proteogenomic signature for fibromuscular dysplasia. *Cardiovasc Res* 2020;116:63–77.
- [62] Kim ES, Serhal M. The diagnosis and treatment of fibromuscular dysplasia: an update for cardiologists. *Curr Treat Options Cardiovasc Med* 2016;18:37.
- [63] Kadian-Dodov D, Gornik HL, Gu X, Froehlich J, Bacharach JM, Chi YW, et al. Dissection and aneurysm in patients with fibromuscular dysplasia: findings from the U.S. registry for FMD. *J Am Coll Cardiol* 2016;68:176–85.
- [64] Young A. My life with fibromuscular dysplasia: a sword of Damocles. *Circ Cardiovasc Qual Outcomes* 2016;9:609–11.